Female Reproductive System



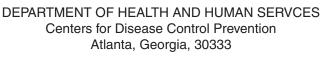



Male Reproductive System



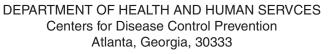



Acute Salpingitis (PID)







Penile discharge, gonorrhea Source: Cincinnati STD/HIV Prevention Training Center

4





Penile chancre, shaft

Source: Dr. John Toney, Southeast STD/HIV Prevention Training Center



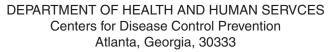



Penile chancre, underside of glans Source: Public Health Agency of Canada

6





Perianal chancre

Source: Negusse Ocbamichael, Seattle STD/HIV Prevention Training Center



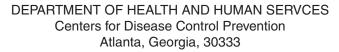



Oral chancre, upper lip Source: Public Health Agency of Canada

8





Oral chancre, lower lip Source: Public Health Agency of Canada

ç







Palmar and plantar rash

Source: Connie Celum, Walter Stamm, Seattle STD/HIV Prevention Training Center

10





Plantar rash

Source: Dr. John Toney, Southeast STD/HIV Prevention Training Center

11





Palmar rash

Source: Dr. John Toney, Southeast STD/HIV Prevention Training Center

12





Alopecia (1)

Source: Dr. John Toney, Southeast STD/HIV Prevention Training Center

13





Alopecia (2) Source: Public Health Agency of Canada

14





Generalized body rash Source: Seattle STD/HIV Prevention Training Center

15





Condylomata lata, labia

Source: Connie Celum, Walter Stamm, Seattle STD/HIV Prevention Training Center

16





Condylomata lata, penis

Source: Dr. John Toney, Southeast STD/HIV Prevention Training Center

17





Mucous patches, oral Source: Seattle STD/HIV Prevention Training Center

18





Congenital syphilis exhibiting classic skin rash
Source: Ron Ballard, Centers for Disease Control and Prevention,
Division of STD Prevention

19



